# Prothèse Totale de Hanche Voie

## Mini Invasive Postérieure

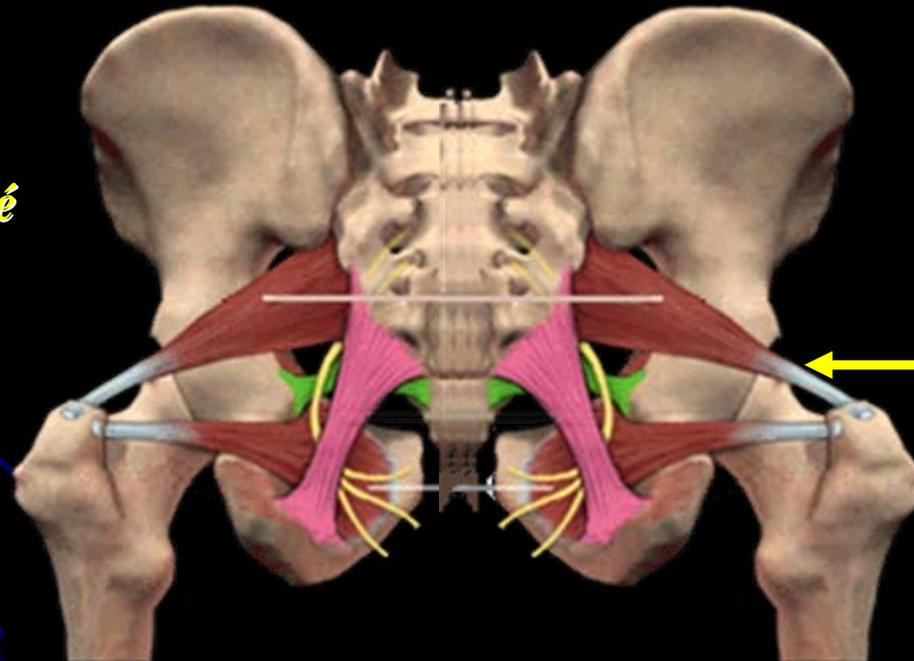

*Abord musculaire limité*

*Respect du Pyramidal*

Pyramidal

# Tracés de l'incision cutanée



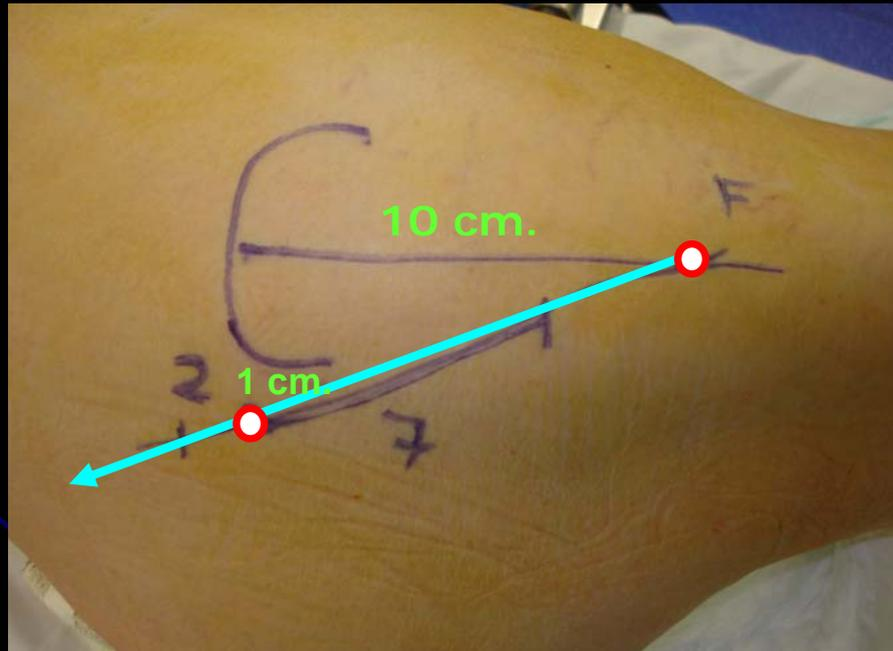

Vue postérieure



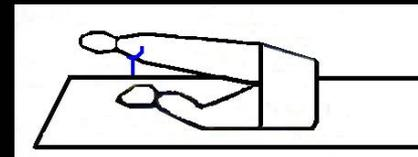

# Incision cutanée et plan superficiel



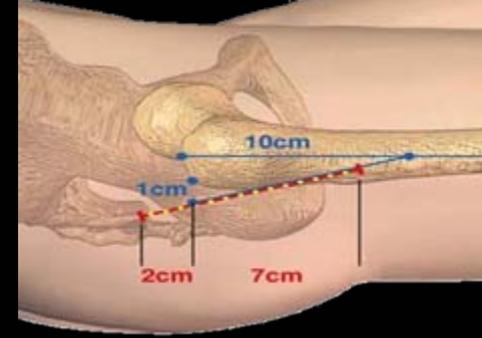

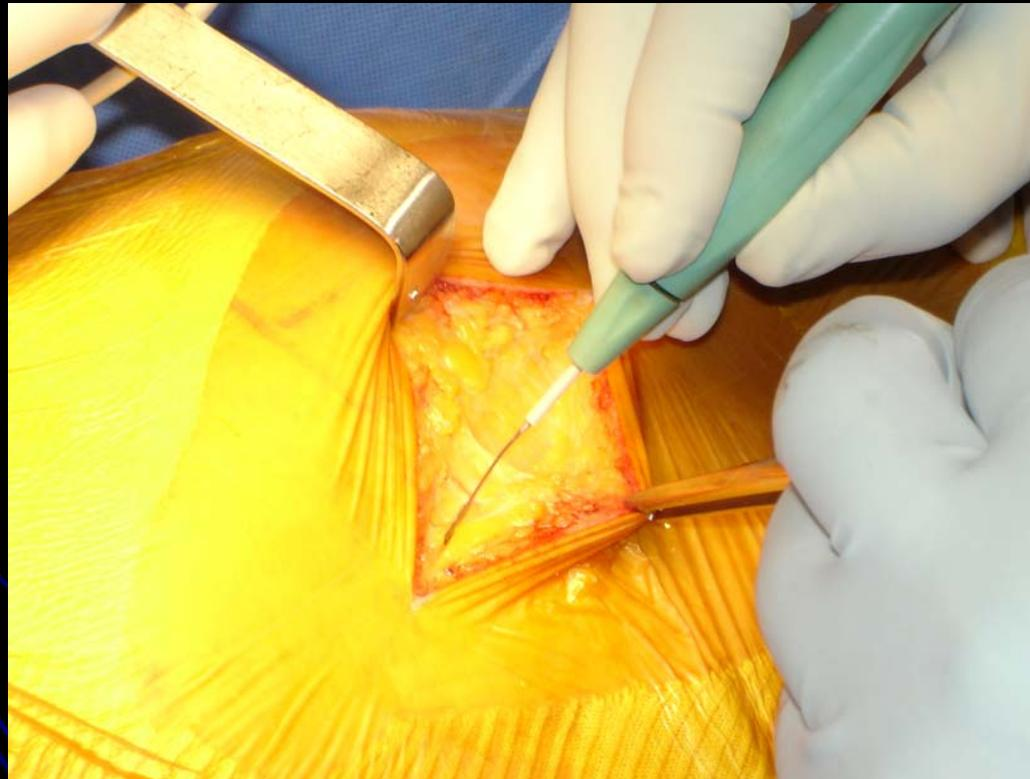

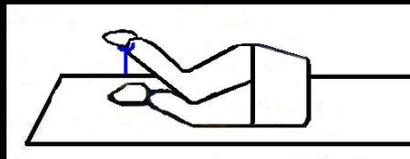

# Discision du grand fessier



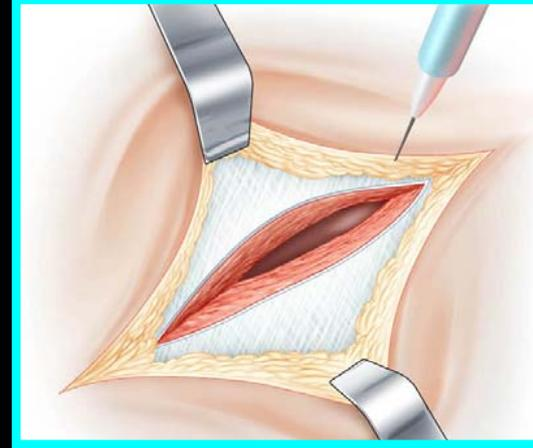

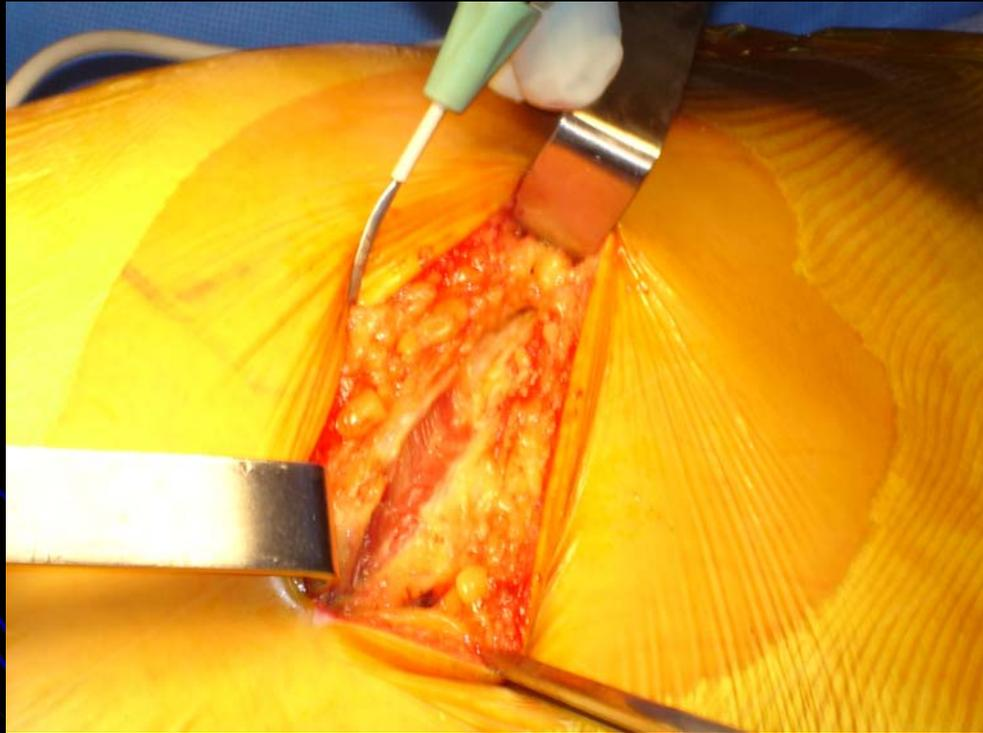

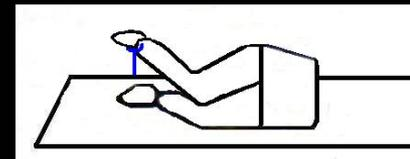

# Discision du grand fessier



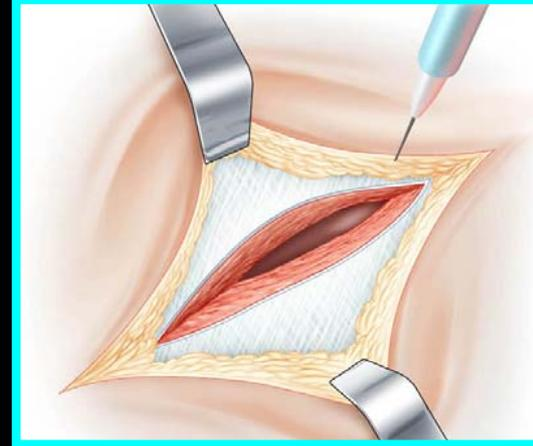

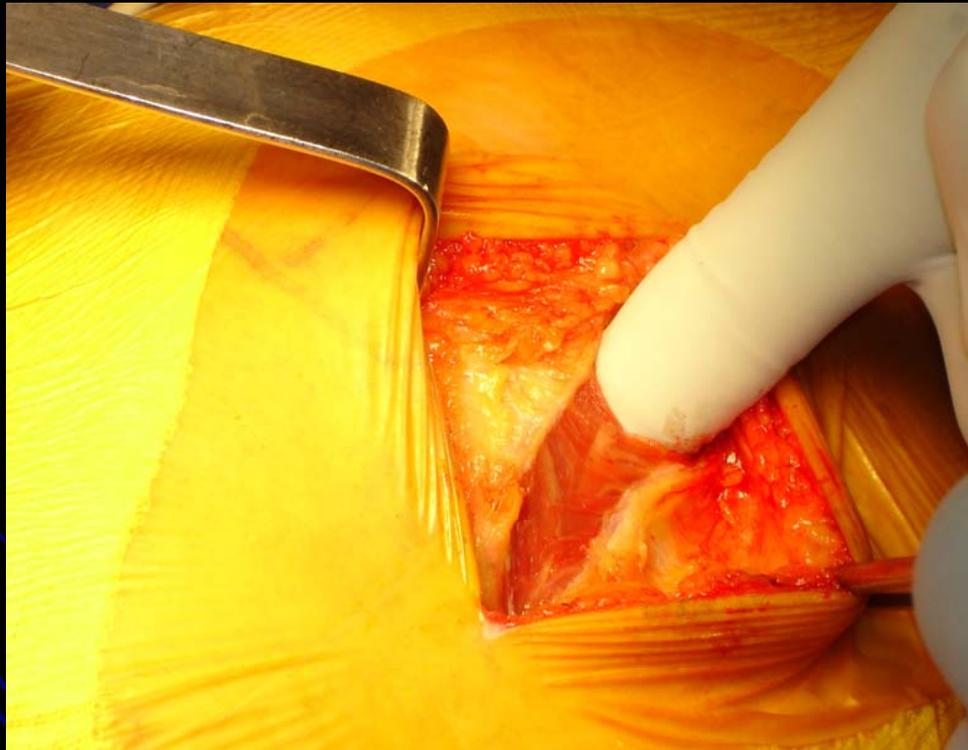

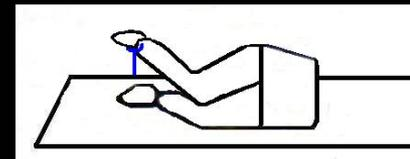

# Discision du grand fessier



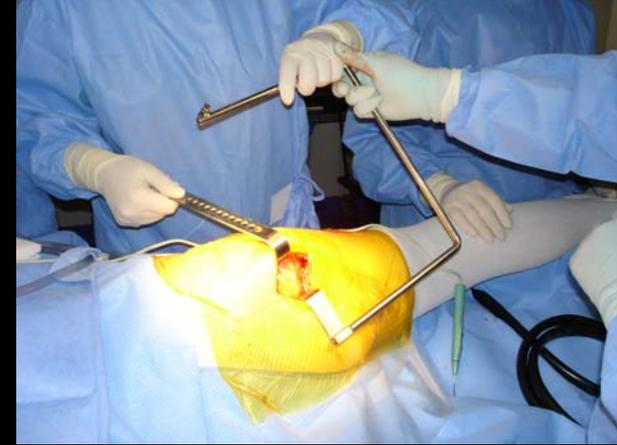

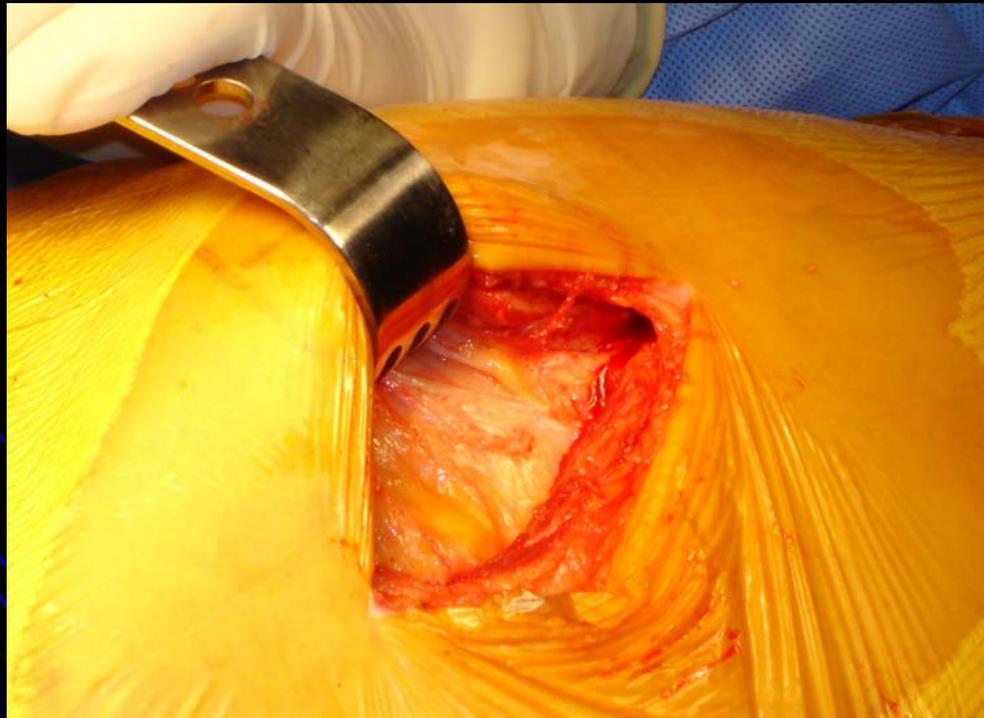

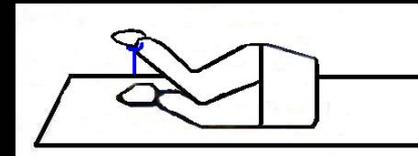

# Exposition des muscles pelvitrochantériens



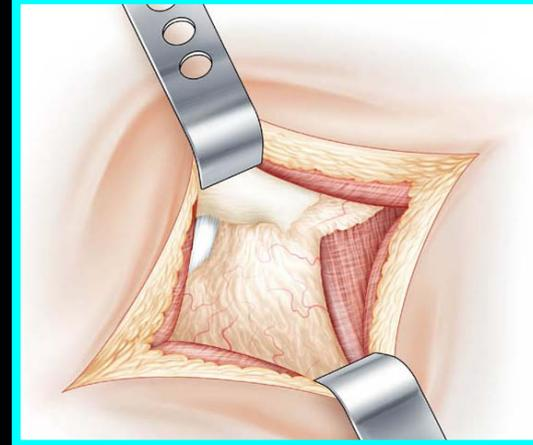

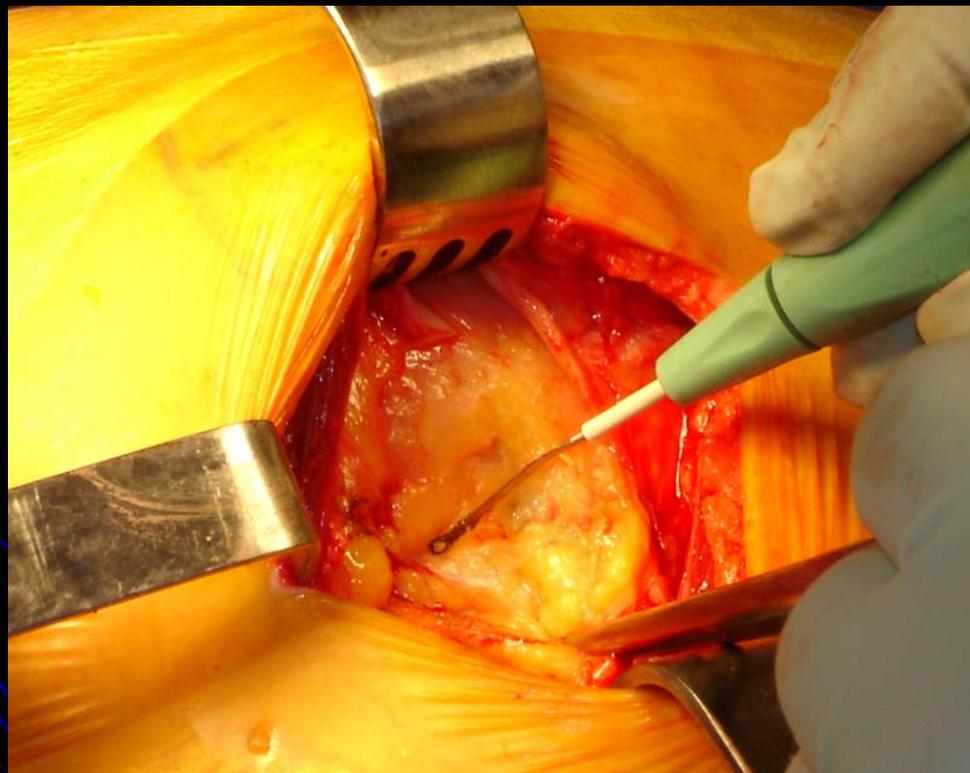

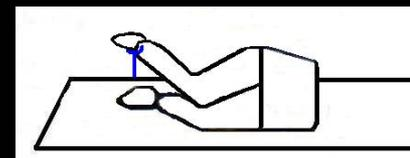

# Exposition des muscles pelvitrochantériens



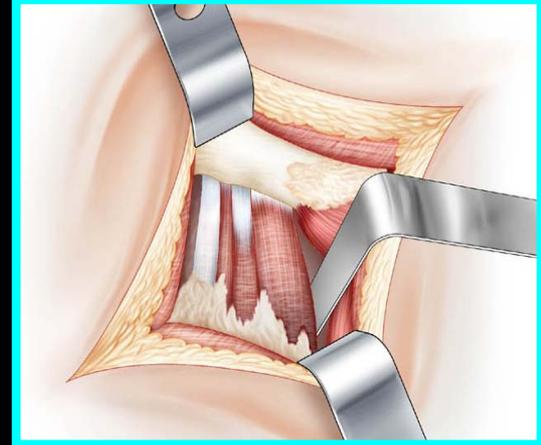

OBTURATEUR INTERNE



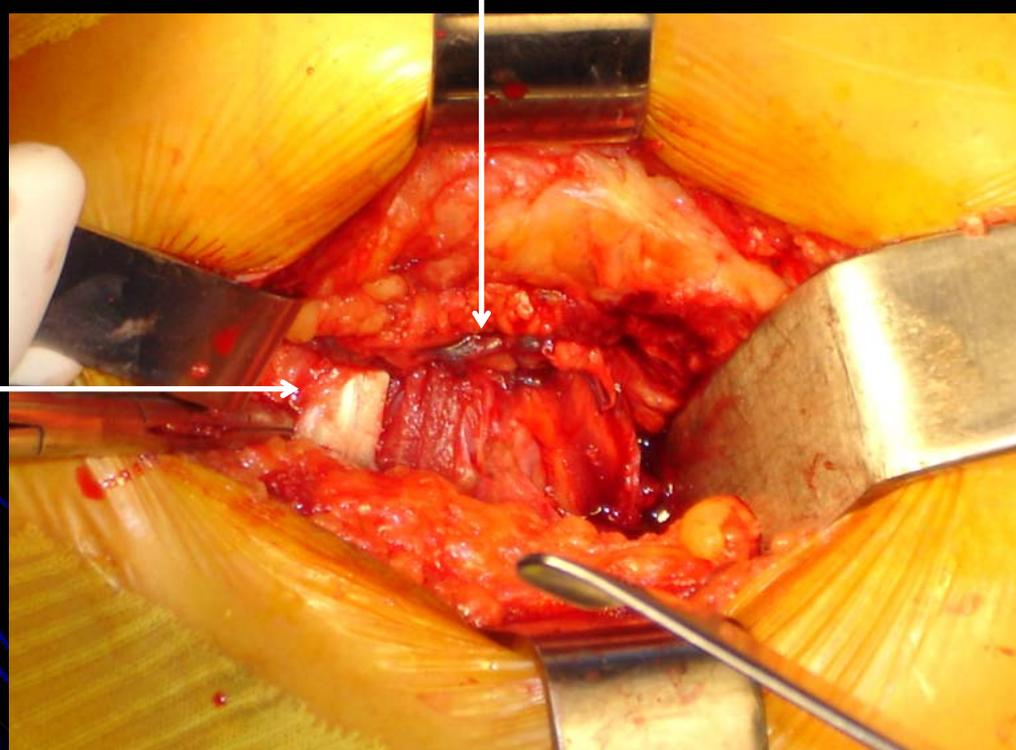

PYRAMIDAL



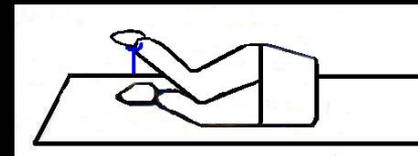

# Exposition des muscles pelvitrochantériens



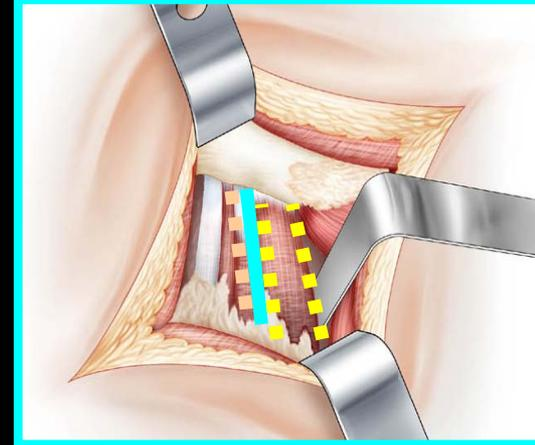

JUMENT SUPERIEUR

OBTURATEUR INTERNE

JUMENT INFERIEUR



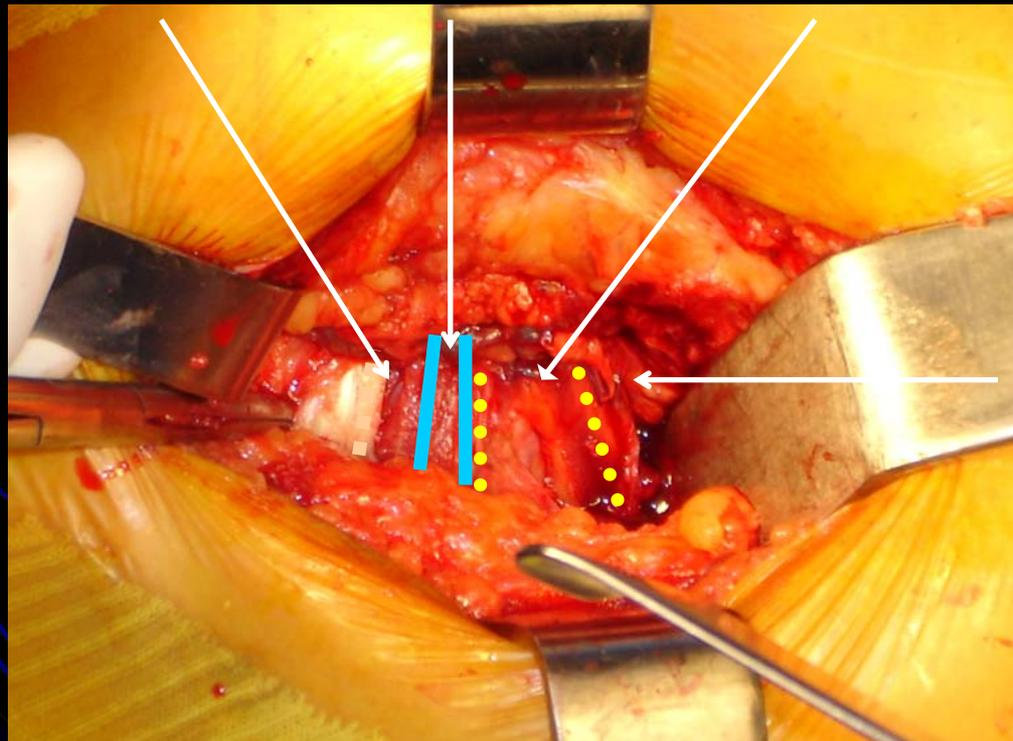

OBTURATEUR EXTERNE

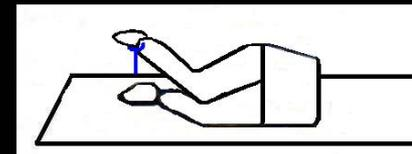

# Section de l'obturateur interne Le Pyramidal est respecté

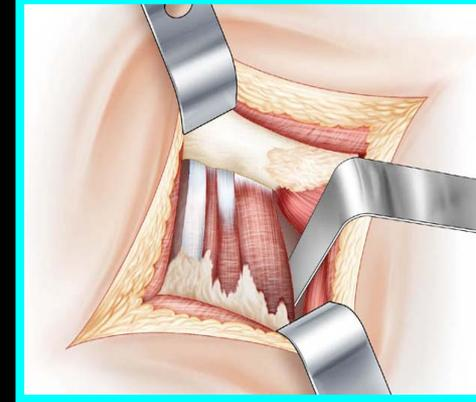

PYRAMIDAL

OBTURATEUR INTERNE



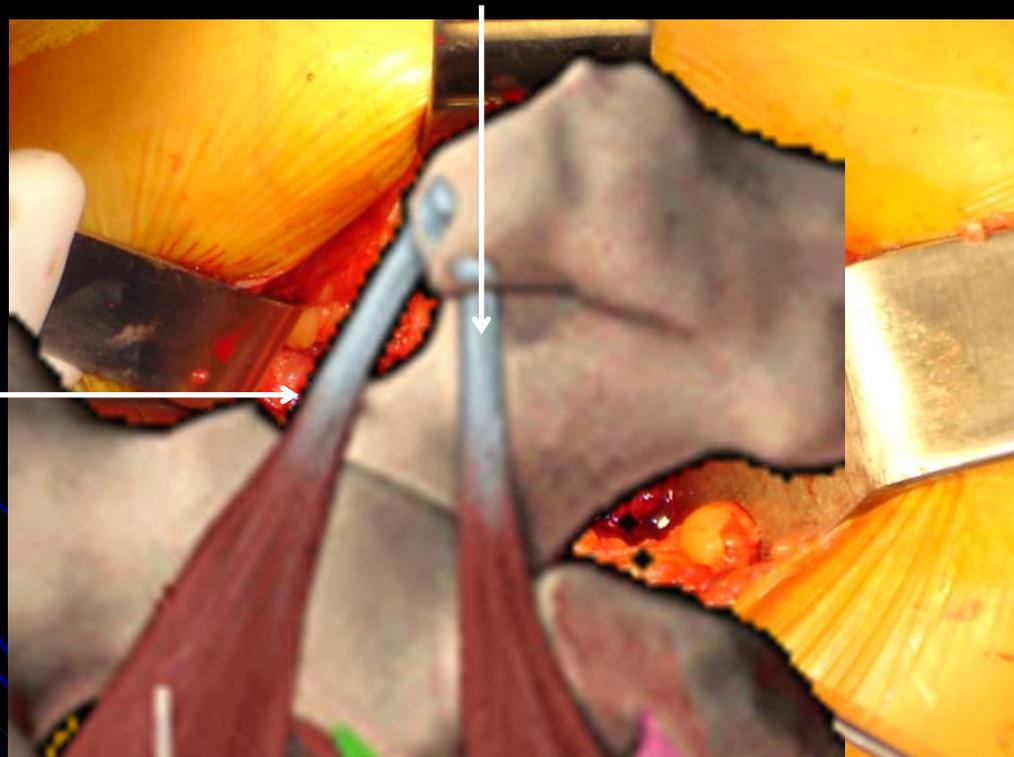

PYRAMIDAL



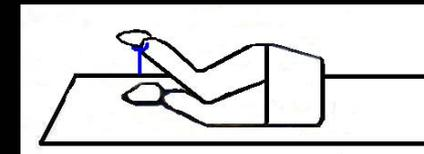

# Ouverture capsulaire



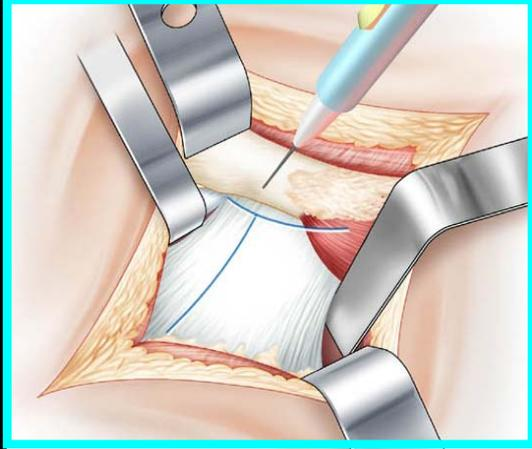

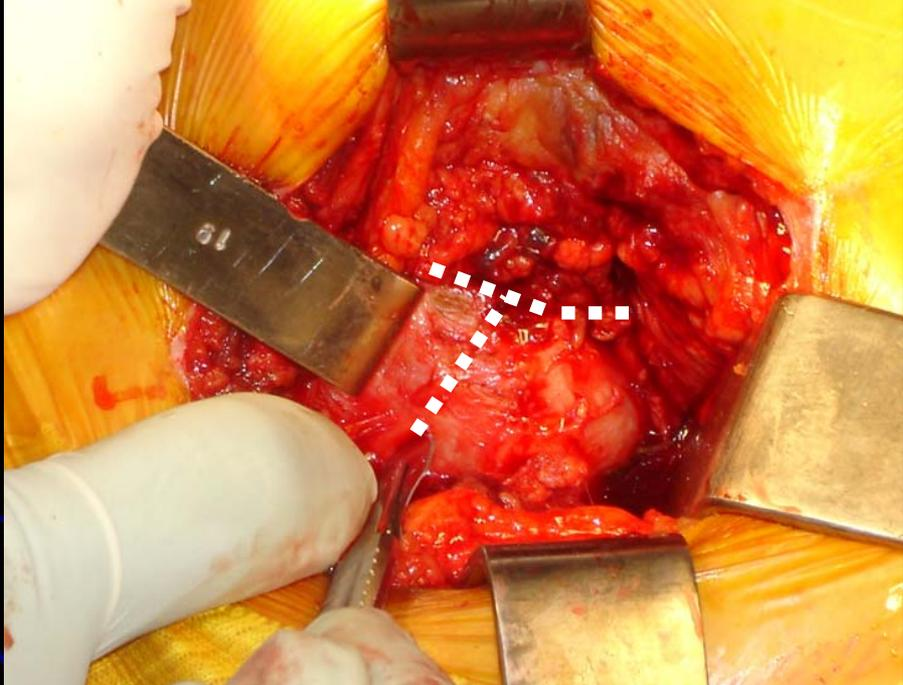

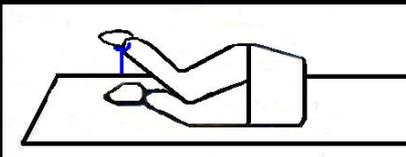

# Ouverture capsulaire



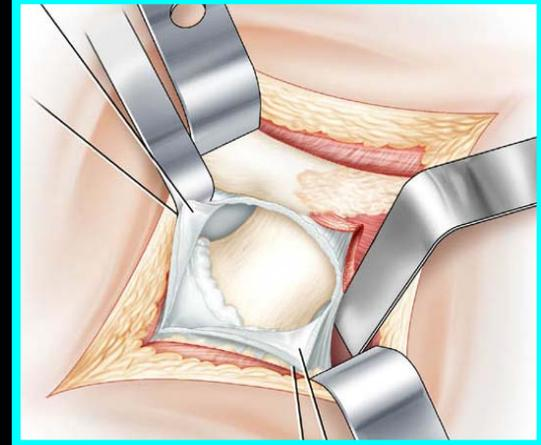

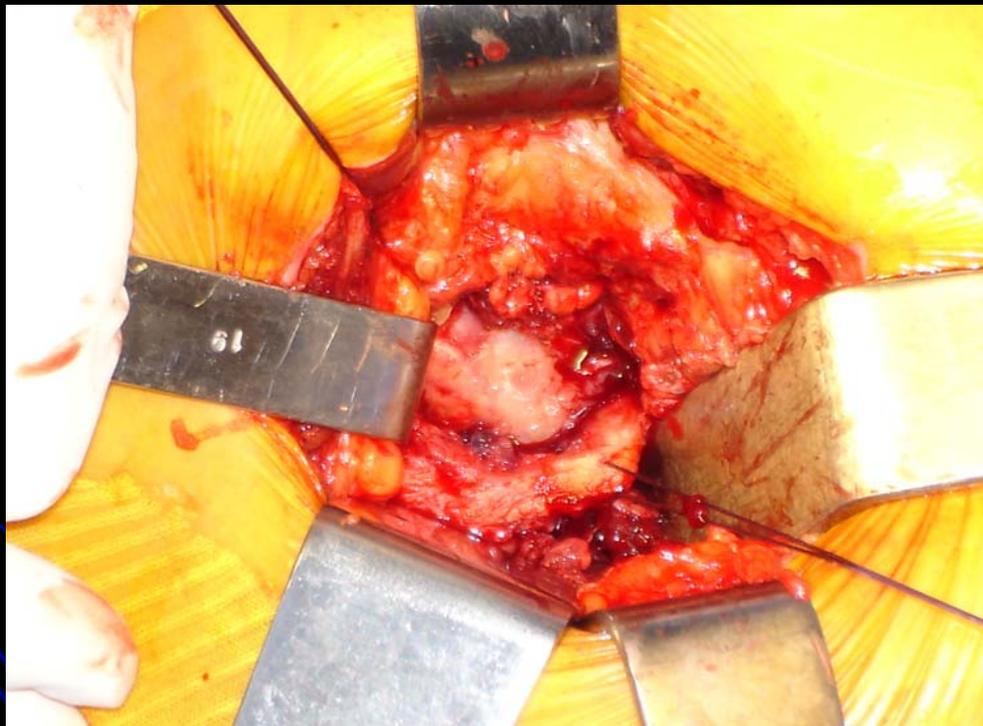

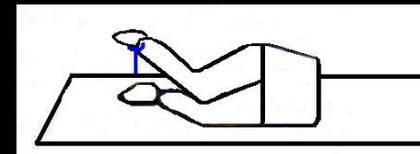

# Luxation de la tête puis section du col



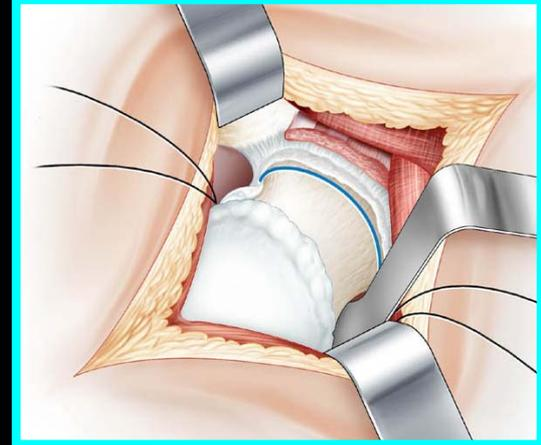

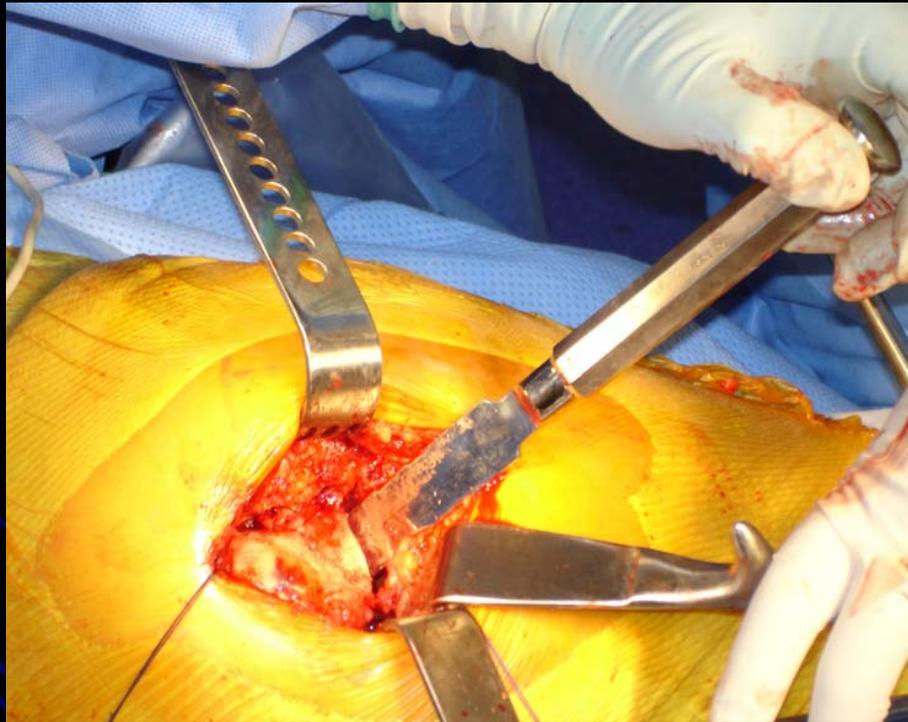

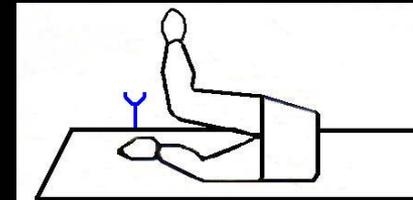

# Exposition du cotyle



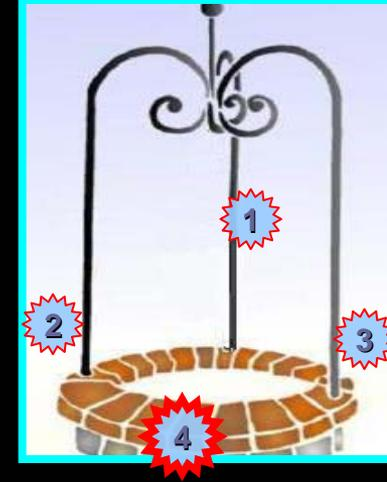

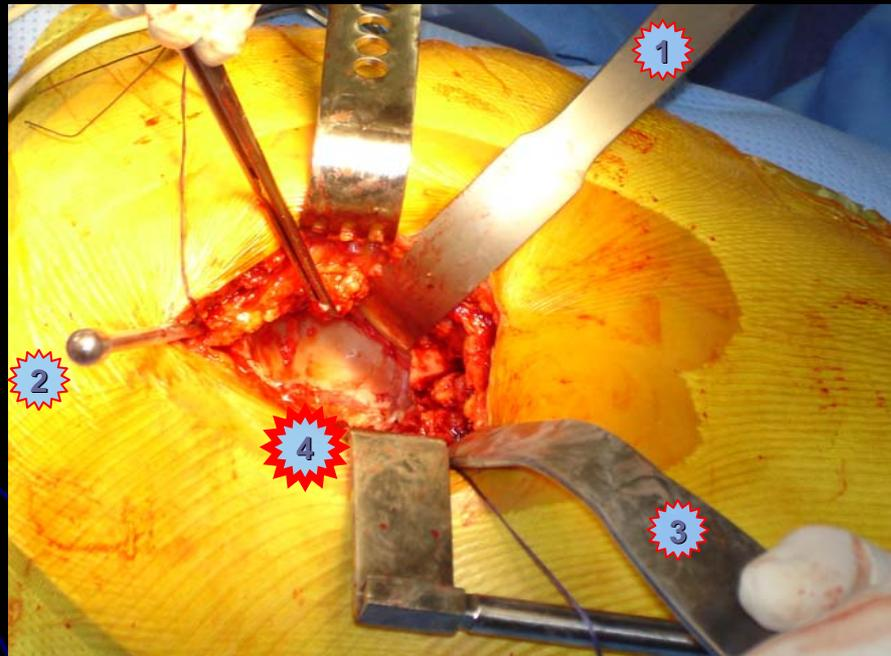

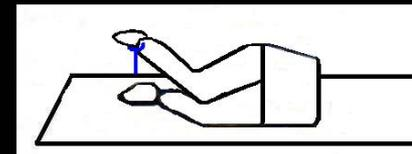

# Fraisage et mise en place du cotyle prothétique



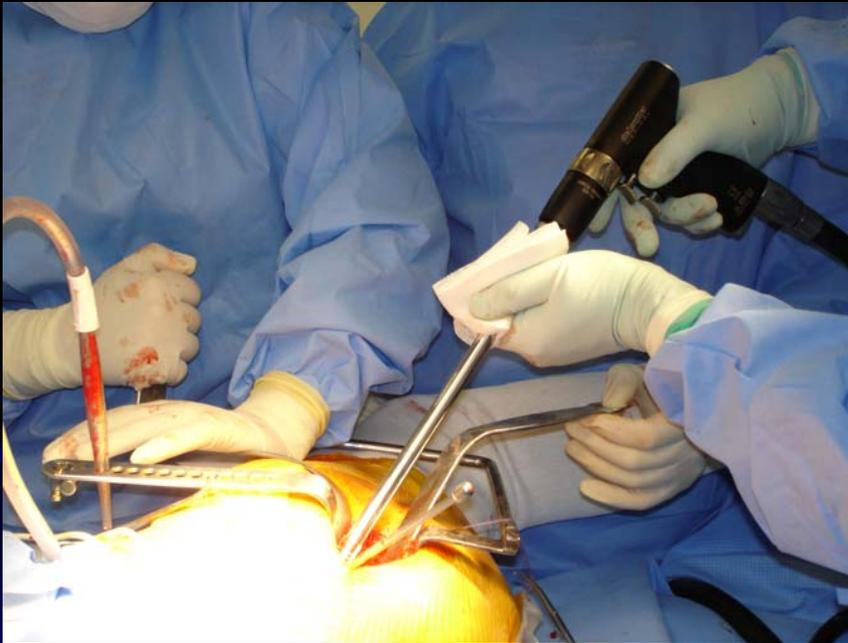

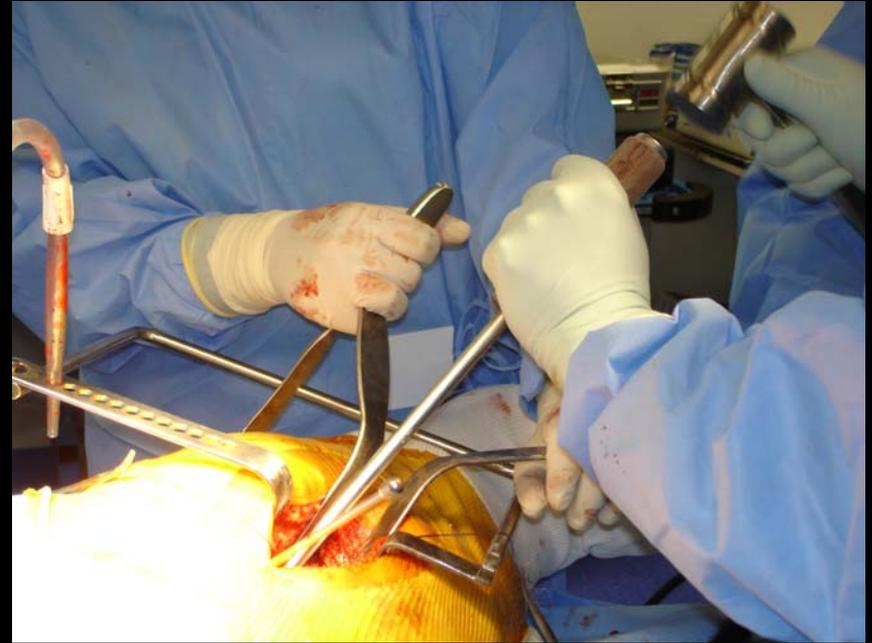

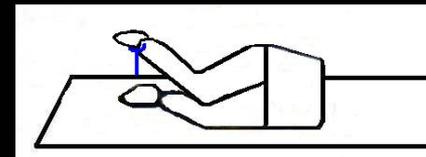

# Fraisage et mise en place du cotyle



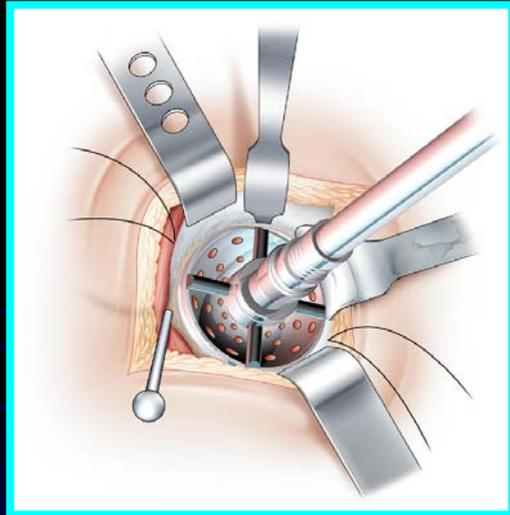

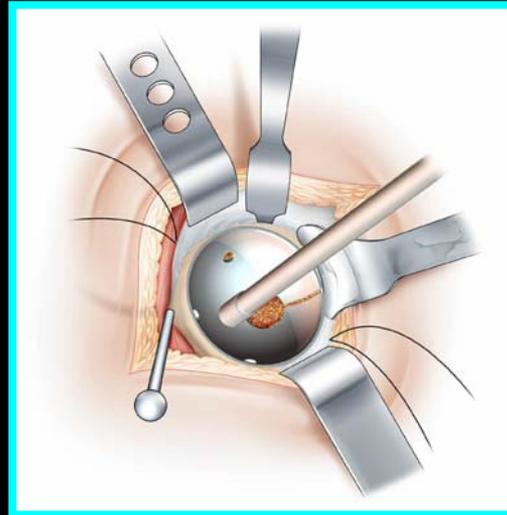

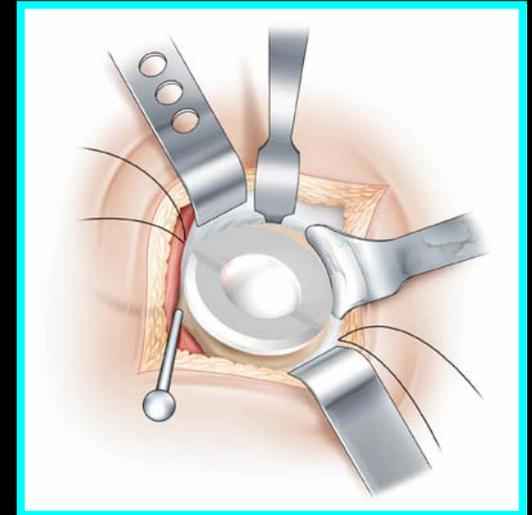

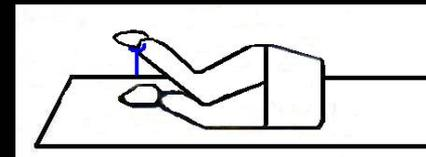

# Exposition du fémur



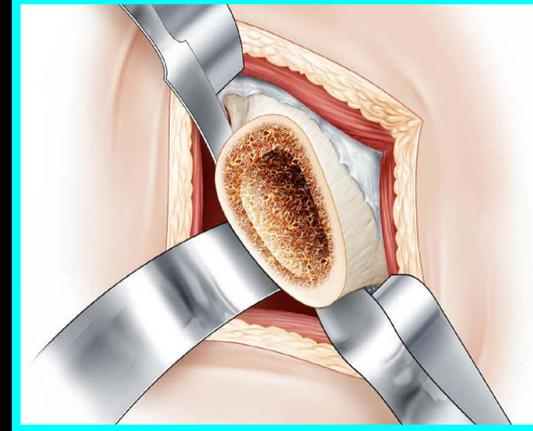

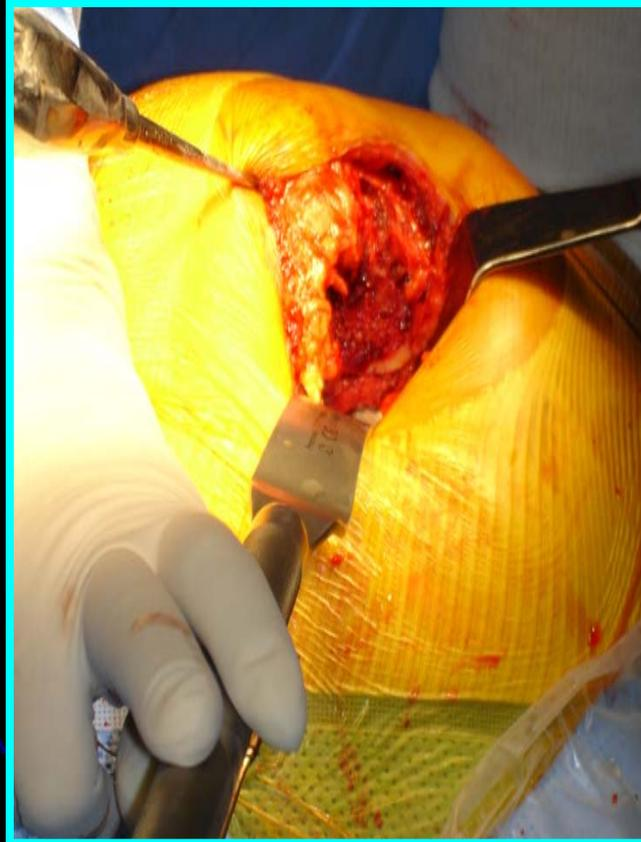

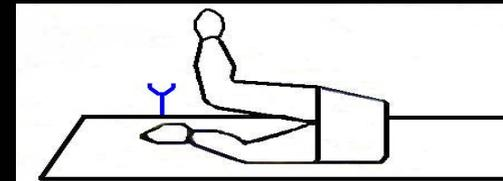

# Passage de la rape fémorale : empreinte de la tige



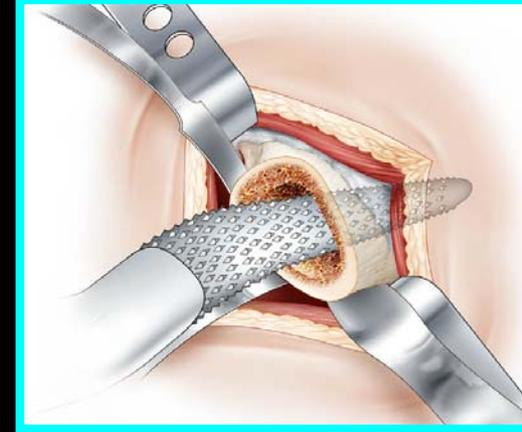

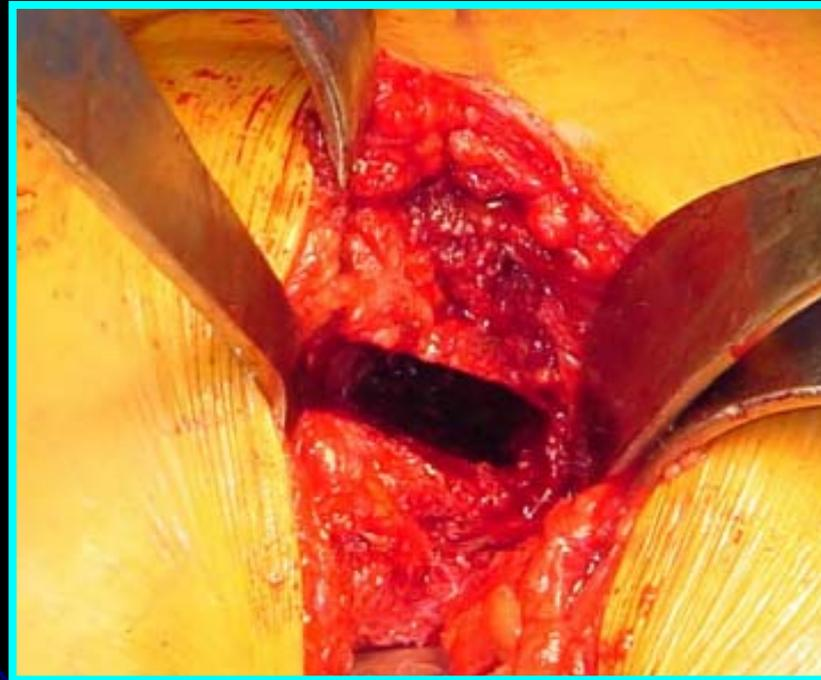

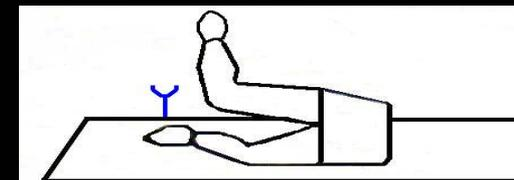

# Fermeture capsulaire



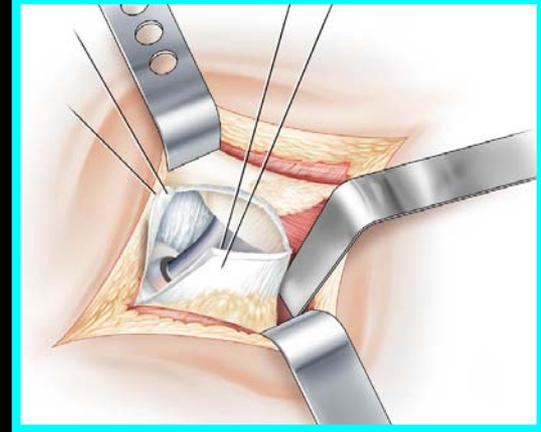

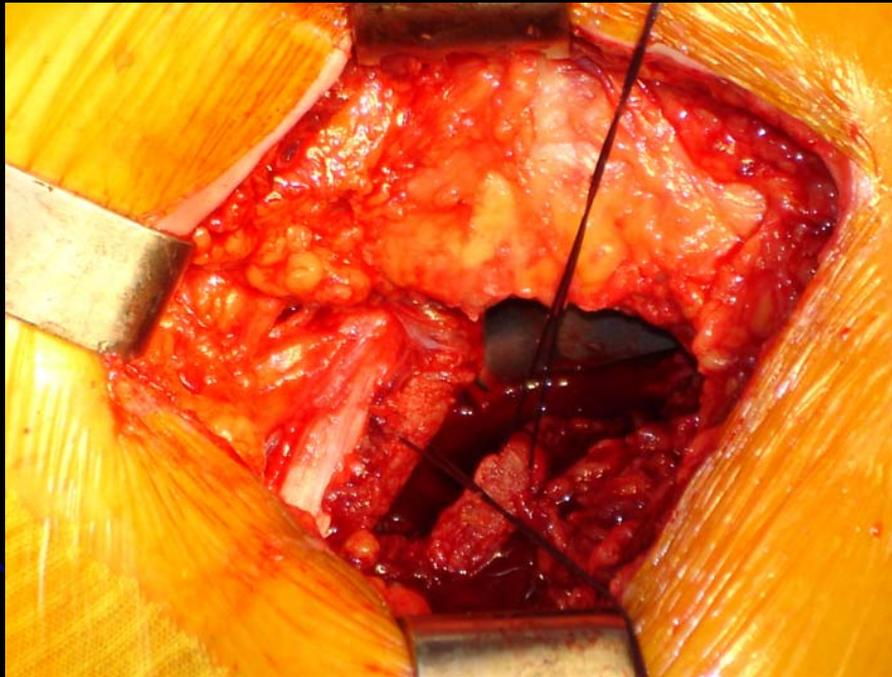

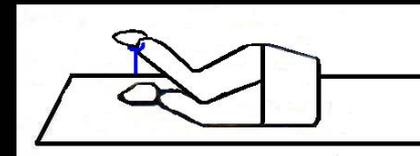

# Fermeture capsulaire



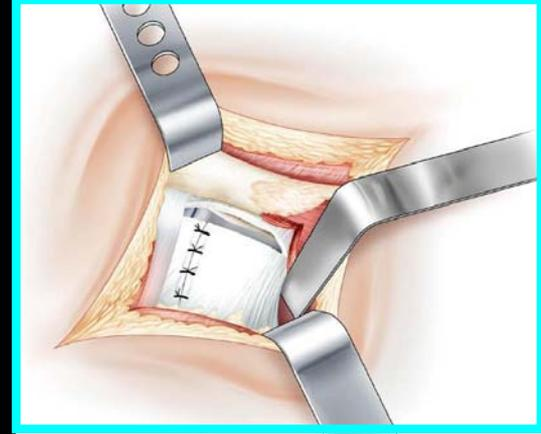

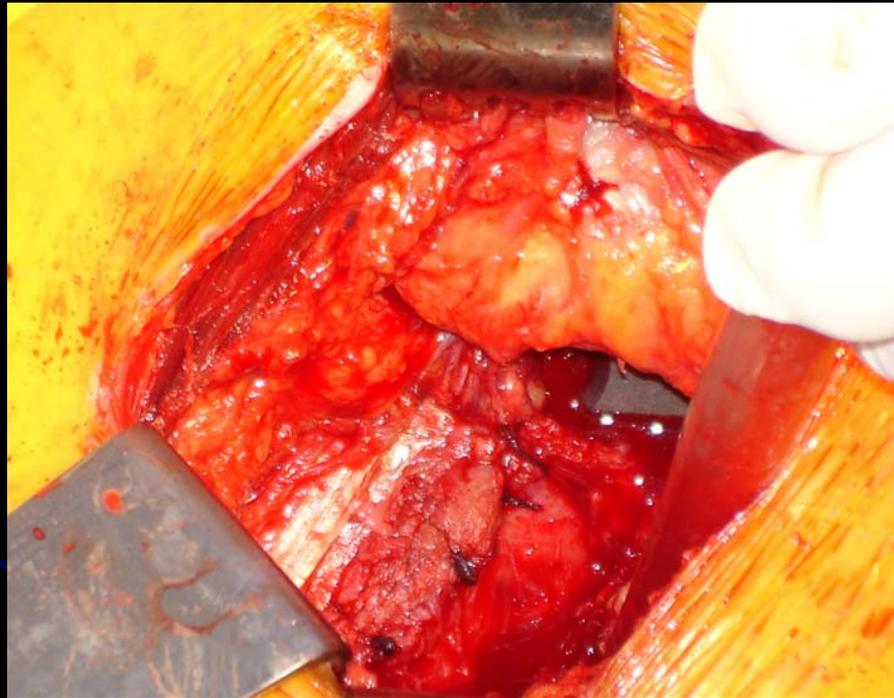

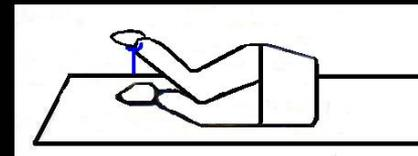

# Fermeture cutanée par surjet intradermique

